

Male

Testes (plus epididymis and vas deferens)

Penis

Prostate gland

Bulbourethral glands (cat/horse)

Bulbus glands (dog)

Vesicular glands (horse)

Canine



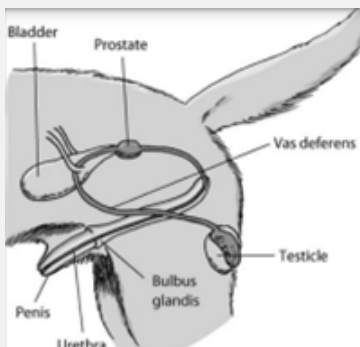

Feline



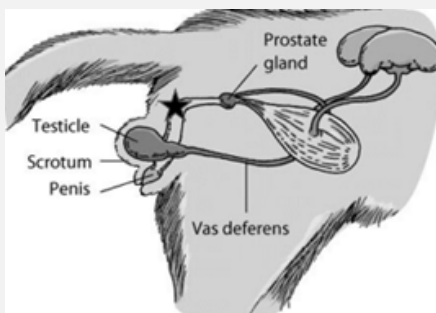

Equine



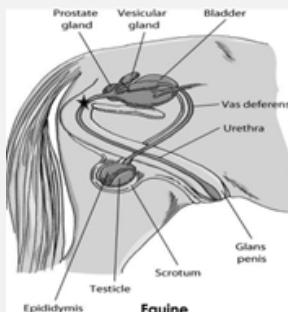

Testicle Anatomy



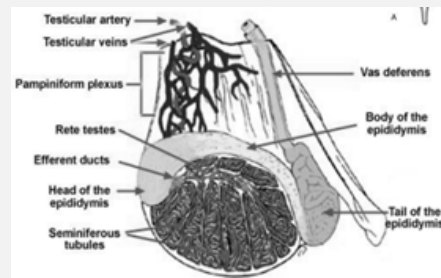

Penis Anatomy



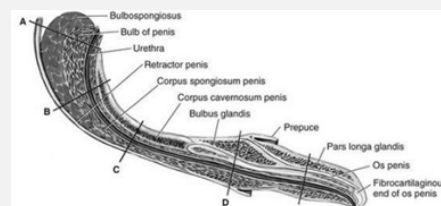

Female

Ovaries

Oviducts (Fallopian tubes)

Uterus (Horns and body)

Cervix

Vagina

Vulva

Canine and Feline



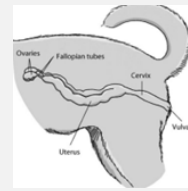

Canine and Feline



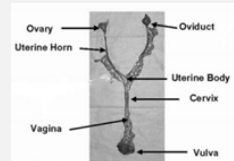

Equine

